

Diabetic Foot Ulcer

Jennifer Fong, DPM, Alan Sally, DPM
- Brownsville, PA



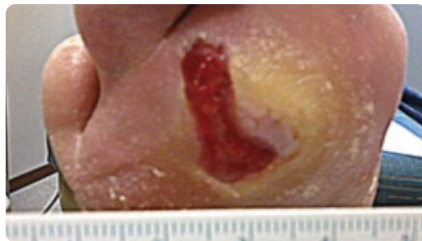

Prior to Treatment
2.5 cm²



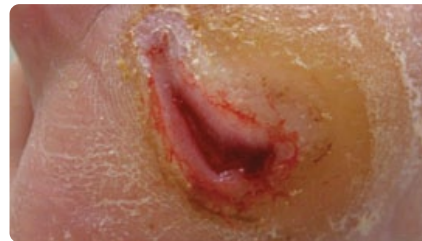

Day 7: After 1 Excellagen
Treatment (0.9 cm²)



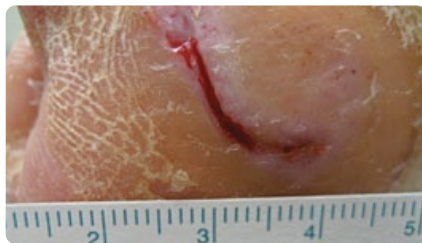

Day 51: After 5 Excellagen
Treatments (0.1 cm²)



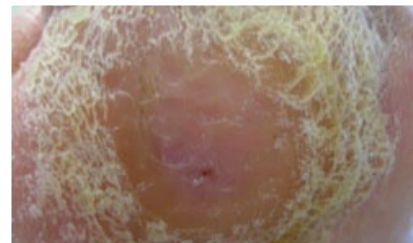

Day 75: After 8 Excellagen
Treatments. Wound Healed

Patient Data	
Age	65
Sex	Male
General Health Status	Diabetes, PAD, Hypertension, Basal Cell Carcinoma
Wound	Full-thickness, sub-3 rd right metatarsal head. Present for 5 months
Prior Treatments	Debridement (weekly), silver alginate, Medihoney
Excellagen Treatment	8 treatments during 10 weeks

Excellagen is indicated for the management of wounds. Although many patients benefit from the use of the product, results may vary. Please see full prescribing information.