

Diabetic Foot Ulcer

Lawrence A. DiDomenico, DPM, Youngstown, OH

“Excellagen demonstrated excellent healing abilities while allowing the patient to continue treatment as an office based patient.” - Lawrence A. DiDomenico, DPM



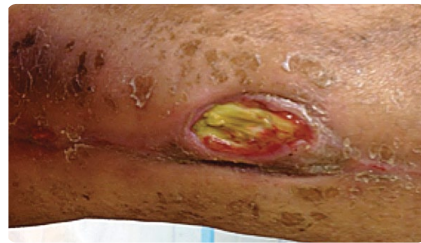

Prior to Treatment
4.2 cm²



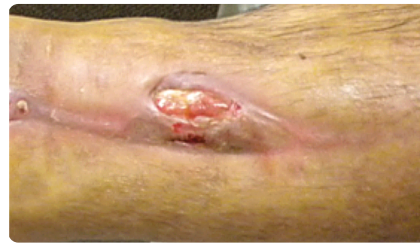

Week 7: After 7 Excellagen
Treatments. 3.4 cm²



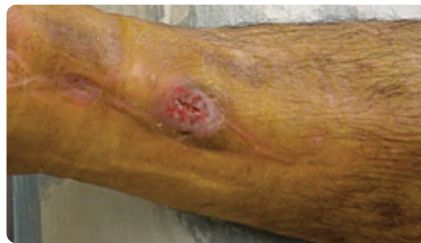

Week 11: After 11 Excellagen
Treatments. 0.8 cm²



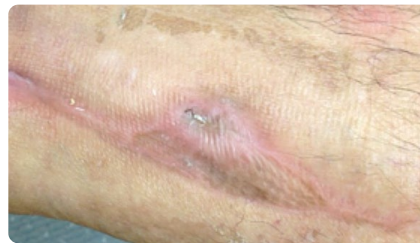

Week 15: After 13 Excellagen
Treatments. Wound Closure

Patient Data	
Age	48
Sex	Male
General Health Status	Diabetes, Smoker
Wound	Lower left extremity neuropathic ulcer. present for 10.5 weeks
Prior Treatments	Wound Vac and Skin Graft
Excellagen Treatment	Weekly for 13 weeks

Excellagen is indicated for the management of wounds. Although many patients benefit from the use of the product, results may vary. Please see full prescribing information.